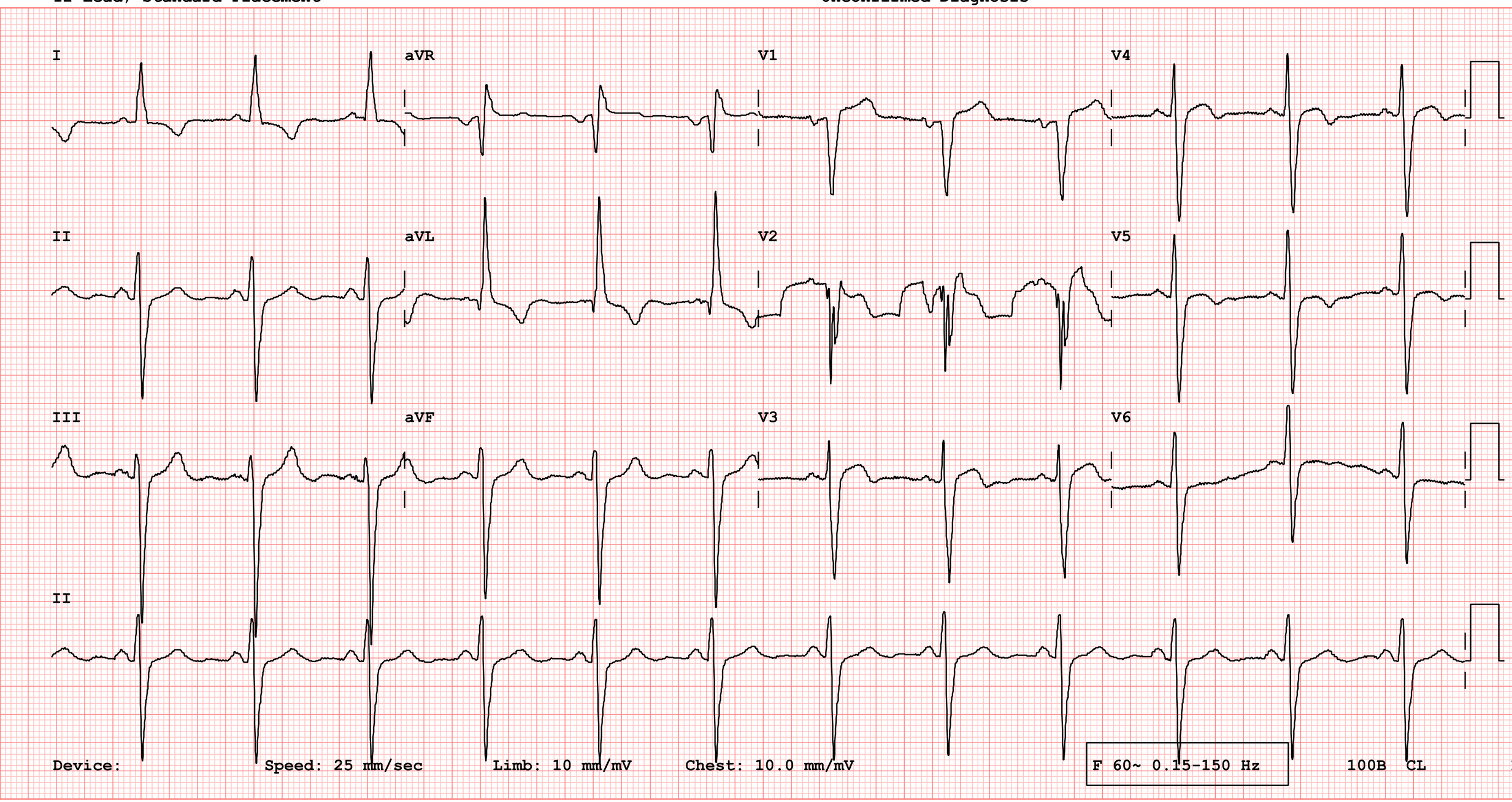
KANCHA JAMPAIAH 30/08/2021 10:52:49

60 Years Male SRINIVASA HEART CENTRE,HNK,WGL.

Rate	74	. SINUS RHYTHM	normal P axis, V-rate 50- 99
RR	811	. PROBABLE LEFT ATRIAL ENLARGEMENT	P >50mS, <-0.10mV V1
PR	144	. LEFT BUNDLE BRANCH BLOCK	QRSd>120, broad/notched R
QRSD	121		
QT	407		
QTcB	452		
QTcF	436		
--AXIS--			
P	52		
QRS	-60		
T	124		

- ABNORMAL ECG -

12 Lead; Standard Placement Unconfirmed Diagnosis



Device: Speed: 25 mm/sec Limb: 10 mm/mV Chest: 10.0 mm/mV F 60~ 0.15-150 Hz 100B CL P?